

Seroprevalence of *Toxoplasma gondii* in human and chickens (*Gallus domesticus*) with histological effects on the internal chicken organs in AL-Door district, Salahdin province

Sinai Najy Muhsin Al-doury¹, AlShaima Mohammed Jasim², Ali Mohammed Abed² and Saria Naji Muhsen²

¹ College of Dentistry, University of Tikrit.

² Department of Biology, College of Science, University of Tikrit.

Received:10/5/2018 / Accepted:28/8/2018

ABSTRACT: The present study included seroprevalence detection of *Toxoplasma gondii* in human and chickens (*Gallus domesticus*) in AL-Door district, Salahdin province, and the histological effects of *T. gondii* on some of internal organs (brain, kidneys, liver and muscles) from chickens. Positive seroprevalence result for human toxoplasmosis was recorded 22.3% with highest prevalence for positive IgG that reported 14.1%. Based on gender, significant increasing was recorded for toxoplasmosis in males 27.3% when compared with female 12.7%, while according to age, significant variances were reported among the age groups, the highest seroprevalence was 27.8% in age group 31-40 years. For seroprevalence of chicken toxoplasmosis, the percentage of positive results was 66.7%. Different histological effects were recorded in the current study such as congested blood vessels in the brain cortex tissue with vacuolation in the outer regions of brain, atrophied glomeruli in the renal cortex, masses of hepatocytes with presence of Kupffer cells, also cellular aggregation of fibroblast and WBCs in muscles.

Key words: Toxoplasmosis, *Toxoplasma gondii* prevalence, Histological effects.

Introduction

Toxoplasmosis is an important cosmopolitan zoonotic disease caused by coccidian parasite *Toxoplasma gondii* that belong phylum Apicomplexa (1). *T. gondii* is an obligate intracellular parasite that has a sexual cycle in the definitive host (cats and other felidae) and asexual cycle in all warm-blooded animals as intermediate hosts (2). Human toxoplasmosis occurs via consuming tissue cysts from undercooked meat, eating or drinking contaminated food with infective stage that called oocysts and the accidental ingestion of oocysts from the environment. Cats play the main role in the life cycle of *T. gondii* because these animals become infected by eating infected intermediate hosts, for

example, birds and rodents. Also cats excrete environmentally resistant oocyst with the feces (3). Risk of toxoplasmosis occurs in the first 3 months of the pregnancy, the fetus will be at risk of abortion or congenital problems such as hydrocephalus, microcephalus and mental retardation (4).

The present study aimed to detect seroprevalence of *T. gondii* in human and chickens (*Gallus domesticus*) in AL-Door district, Salahdin province, and the histological effects of *T. gondii* on some of internal organs from chickens.

Materials and Methods

Collection of Specimens

A total number 184 of serum specimens were collected from both male 121 and female 63 that aged between 10-40 years old who raise chickens in Al-Door district and a total number 264 of serum specimens were collected from their chickens. Collection of samples was performed during January to April of 2018. Serological and histological tests were carried out in laboratories of Veterinary College, Tikrit University.

Serological Study

According to manufacturer's instructions, seroprevalence of toxoplasmosis was detected by using *Toxoplasma gondii* IgG/IgM Rapid Test-Cassette (CTK Biotech, USA) for serum specimens of human and Toxo-Latex slide agglutination (Spinreact, Spain) for serum specimens of chickens.

Histological Study

The infected chickens were dissected and some of internal organs (brain, kidneys, liver and muscles) were recovered carefully. Then according to (5), histological sections were prepared.

Results and Discussion

Seroprevalence of Toxoplasmosis

In the present study, positive seroprevalence for human toxoplasmosis was recorded 22.3% and negative seroprevalence was 77.7%. IgM was detected in 4.9% of the total examined persons and IgG was reported in 14.1%, while both IgM and IgG were reported 3.3% (Table 1).

Table (1): Seroprevalence of human toxoplasmosis in Al-Door district.

| Total No. of examined persons | Positive results | Negative results | IgM | IgG | IgM and IgG |
|-------------------------------|------------------|------------------|---------|-----------|-------------|
| | n (%) | n (%) | n (%) | n (%) | n (%) |
| 184 | 41 (22.3) | 143 (77.7) | 9 (4.9) | 26 (14.1) | 6 (3.3) |

This study agreed with study of (6) in Baiji district, Salahdin province, while

disagreed with another studies in AL-Hawija, district, Kirkuk province (6), Al-Najaf province (7) and Wasit province(8).

Prevalence of human toxoplasmosis has different rates in the world according to many factors such as nutritional habits, lifestyle, socio-economic conditions and geographic area (9,10).

According to the current study, presence of toxoplasmosis in Al-Door district may due to most of families still raise different animals such as chickens, sheep and cattle, which are intermediate hosts and increasing in the number of stray cats. Also lacking the knowledge of the parasite and its transmission methods. In addition, AL-Door district lacks chlorinated drinking water and most of families in that area depend on chickens as a fresh source for meat.

In our study, prevalence of human toxoplasmosis IgM was higher than studies of (11) and (12) who that mentioned IgM 5%. While for human toxoplasmosis IgG, the present study was recorded lower percentage when compared with IgG 36% and IgG 46.75% by (11) and (12), respectively. Also the percentage for prevalence of IgM and IgG was lower than (11) and (12) which reported 13.45% and 47.40%, respectively.

Based on some of risk factors (gender and age), significant increasing was recorded for toxoplasmosis in males 27.3% when compared with female 12.7% with non-significant differences between males and females for presence of immunoglobulins (Table 2).

Table (2): Seroprevalence and presence of immunoglobulins of human toxoplasmosis according to gender in Al-Door district.

| Gender | Positive results n (%) | Negative results n (%) | Total n (%) | Presence of immunoglobulins | | | Total n (%) |
|-----------------------------|---------------------------|---------------------------|----------------|-----------------------------|---------------------|---------------------|----------------|
| | | | | IgM n (%) | IgG n (%) | IgM & IgG n (%) | |
| Males | 33 (27.3) | 88 (72.7) | 121 (65.7) | 8 (24.2) | 21 (63.7) | 4 (12.1) | 33 (80.5) |
| Females | 8 (12.7) | 55 (87.3) | 63 (34.3) | 1 (12.5) | 5 (62.5) | 2 (25.0) | 8 (19.5) |
| Total | 41 (22.3) | 143 (77.7) | 184 (100) | 9 (21.9) | 26 (63.5) | 6 (14.6) | 41 (100) |
| X ² (P-value) | 5.082 (0.024) * | | | 2.248 (0.134) ns | 3.029 (0.082) ns | 0.002 (0.962) ns | |

ns: no-significant differences and * significant differences.

Some of previous reports had shown higher seroprevalence rates of toxoplasmosis in females as compared to males whereas, other reports were recorded a higher prevalence rate in males as compared to females and the last reports agreed with the present study(13). The differences in the hormonal profiles of males and females may play an important role in determining the susceptibility to parasitic infections (14). It is widely accepted that certain hormones including the sex-associated hormones directly influence the immune system (15). It has been reported that estrogen enhances antibody production and androgen suppress both T- and B- cell immune responses, but immunity in females can be

broken down due to various factors including nutrition, age, reproductive and certain environmental factors (16, 17).

While according to age, significant variances were reported among the age groups, the highest seroprevalence was 27.8% in age group 31-40 years followed by 23.7% and 10.9% in the age groups 21-30 and 10-20, respectively. In addition, highly significant differences were recorded among the age groups for IgG presence with non-significant variances among these groups for IgM also for IgM and IgG (Table 3).

Table (3): Seroprevalence and presence of immunoglobulins of human toxoplasmosis based on age in Al-Door district.

| Age groups | Positive results n (%) | Negative results n (%) | Total n (%) | Presence of immunoglobulins | | | Total n (%) |
|-----------------------------|---------------------------|---------------------------|----------------|-----------------------------|-----------------------|---------------------|----------------|
| | | | | IgM n (%) | IgG n (%) | IgM & IgG n (%) | |
| 10-20 | 5 (10.9) | 41 (89.1) | 46 (25.0) | 3 (33.4) | 1 (3.8) | 1 (16.7) | 5 (12.2) |
| 21-30 | 14 (23.7) | 45 (76.3) | 59 (32.1) | 4 (44.4) | 8 (30.8) | 2 (33.3) | 14 (34.1) |
| 31-40 | 22 (27.8) | 57 (72.2) | 79 (42.9) | 2 (22.2) | 17 (65.4) | 3 (50.0) | 22 (53.7) |
| Total | 41 (22.3) | 143 (77.7) | 184 (100) | 9 (21.9) | 26 (63.5) | 6 (14.6) | 41 (100) |
| X ² (P-value) | 4.944 (0.044) * | | | 3.704 (0.157) ns | 20.544 (0.0006) ** | 1.500 (0.472) ns | |

ns: non-significant differences, * significant differences and ** highly significant differences.

A direct correlation of seroprevalence of *T. gondii* antibody with age of the animals might be related to the fact that as animal became older, its cumulative likelihood for exposure increased or older animals had more opportunities to get infection than the younger ones (18).

For seroprevalence of chicken toxoplasmosis, the percentage of positive results was 66.7% and the percentage of negative results was 33.3% (Table 4).

Table (4): Seroprevalence of chicken toxoplasmosis in Al-Door district.

| Total No. of examined chickens | Positive results | | Negative results | |
|--------------------------------|------------------|------|------------------|------|
| | Number | % | Number | % |
| 264 | 176 | 66.7 | 88 | 33.3 |

The current study agreed with study of (١٩) that recorded 65% for prevalence of toxoplasmosis in domestic chickens in Diwaniyah city, also agreed with study by (٢٠) that mentioned 76.6% for seroprevalence of toxoplasmosis in the turkey in some areas of Mosul province, while disagreed with (٢١) which reported 9% of toxoplasmosis in domestic chickens in AL-Hamdania district, Mosul province.

Chicken is one of the important intermediate host because it feeds from contaminated soil with the oocytes (٢٢). In addition, chickens are considered as one of the most important hosts in the epidemiology of *T. gondii* because they are an efficient source of infection for cats that excrete the environmentally resistant oocysts and because humans may become infected

with *T. gondii* after eating undercooked infected chicken meat (٢٣), (٢٤). The present study suggests that the main reason for prevalence chicken toxoplasmosis due to share chickens and cats in their feeding on the kitchen waste and presence stray cats, as well as that region lacks control over stray cats especially in the last years.

Only asymptomatic of chicken toxoplasmosis infections were recorded in the present study and this agreed with (٢٤) that mentioned birds can be intermediate hosts for *T. gondii* with asymptomatic infections.

Histological study

According to the histological sections for the brain of infected chicken with *T. gondii* (Figure 1), the results showed following: (A) the brain tissue at the cortex (grey matter) demonstrated the presence of congested blood vessels that surrounded by white zone non-neuronal tissue, the outer region also had vacuolations around the pyramidal cells and some of the microglial cells. (B) The cavities around the neurons were well demonstrated with presence of degenerated cells (neurons) in these cavities and appeared as a cellular debris. (C) The brain tissue also included great masses of neural degeneration, which are difficult to recognize from the neural structures of neurons and the other microglial cells appeared as dense bodies. However, (D) the cytoplasm of certain neurons included spherical bodies, which are following a parasite. Otherwise, the other neurons are partially degenerated and surrounded by peripheral cavitation. (E) Control specimen for brain tissue with normal pyramidal cells and blood capillaries.

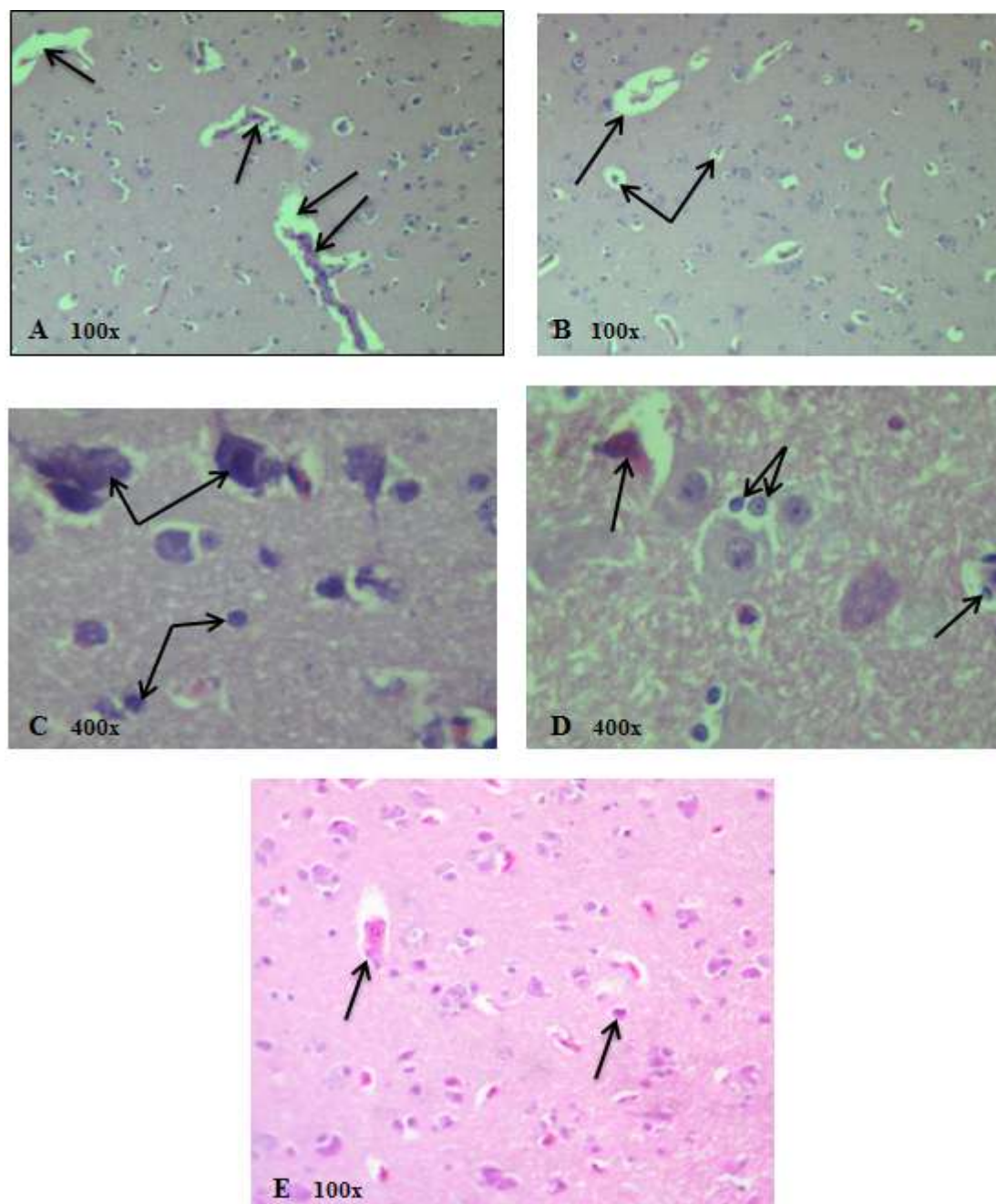

Figure 1: Histological sections for the brain of infected chicken with *T. gondii*.

The present study agreed with the study of (٢٥) that reported congested blood vessels, degeneration and vasculitis in the brain of infected mice with *T. gondii*. Also, the current study agreed with (٢٦) that mentioned a high rate of degenerating neurons associated with presence of *T. gondii* in the brain. This neurodegeneration may due to cell-mediated immunity that confers protection against *T. gondii* through the production of inflammatory molecules such as nitric oxide (NO) and neurons are highly susceptible to NO.

For kidneys of infected chicken with *T. gondii*, the histological sections (Figure 2) showed as following: (A) the renal cortex was including the presence of atrophied glomeruli with a great aggregation of lymphocytes and other WBCs on it's surface. Also, the mass of parasite could be recognized in-among WBCs. (B) The lymphocytic mass on the surface of glomerulus of kidney was well demonstrated which also extended along the periphery of glomerulus. (C) The proximal and distal convoluted tubules of the renal cortex were infiltrated by lymphocytes. (D) Medulla of

kidney, reveal that the renal tubules were surrounded by lymphocytes and other WBCs infiltration. In addition, the lumen of these tubules was containing renal filtration. (E) The interstitial connective tissue of the renal medulla was thickened (hyperplasia) with collagenous fibers, which had many fibroblasts

and lymphocytes. The renal tubules commonly shrunk from the basement membrane and a space was noted between the epithelial cells lining and the basement membrane with a few cellular debris in the lumen of these tubules. (F) Renal cortex with normal glomerulus.

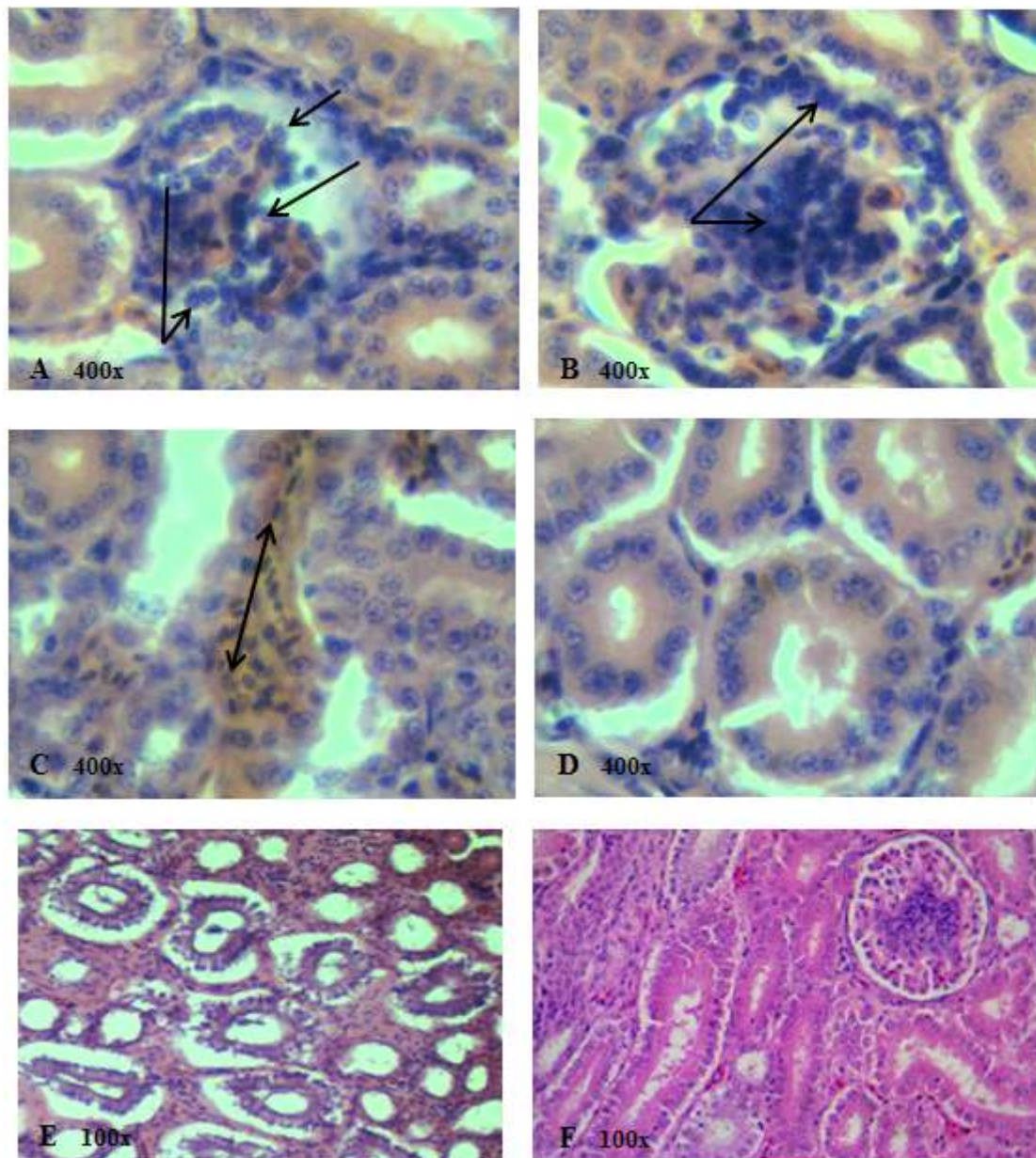

Figure 2: Histological sections for kidneys of infected chicken with *T. gondii*.

Result of the present study agreed with (١٢) that reported mild degree of congestion in renal parenchyma, clear urinary spaces in glomeruli and coagulative type of necrosis at some places that was indicative of severe inflammatory reaction. Also, at few places

nuclei of tubular epithelial cells were condensed and pyknotic.

The liver tissue (Figure 3) was containing masses of hepatocytes (A), which are surrounded blood sinusoid with presence of Kupffer cells and parasite. (B) The hepatocytes were surrounded by lymphocytes in the form

of diffusion and focal aggregation; also, the parasite could be recognized in the cells and blood sinusoids. (C) The hypertrophy of hepatocytes was demonstrated also with

presence of cells debris in the sinusoids. (D) Control specimen with normal liver parenchyma.

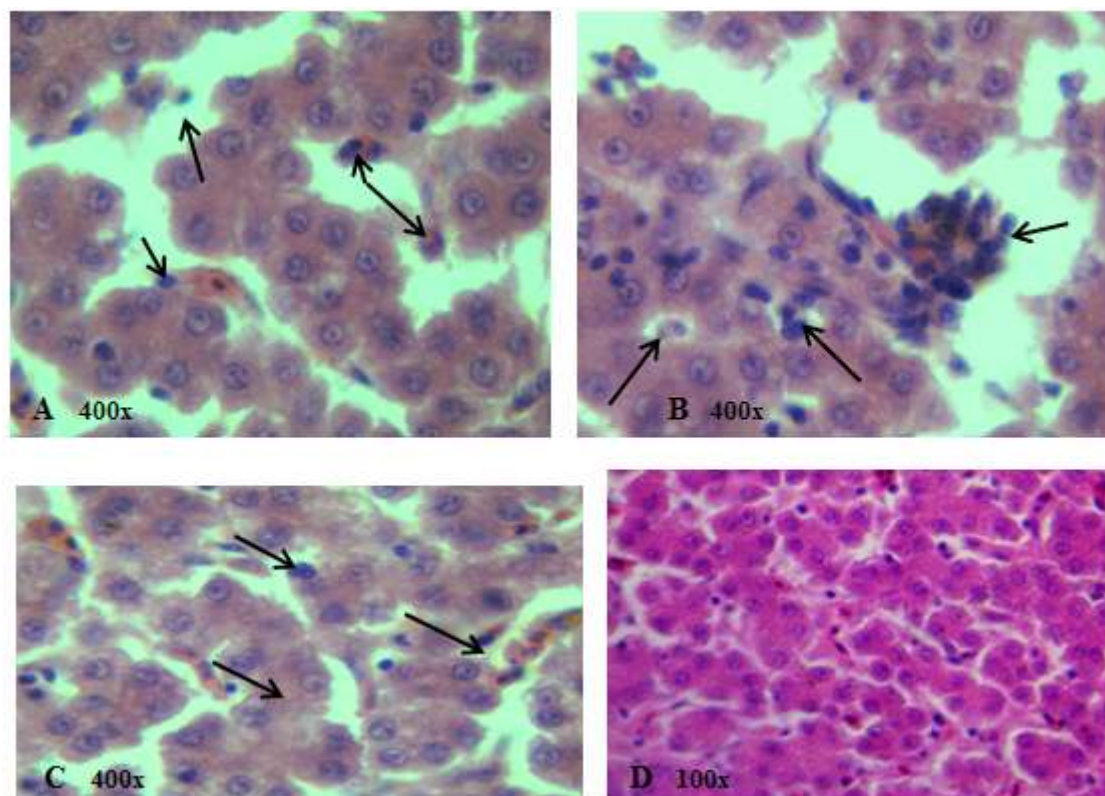

Figure 3: Histological sections for liver of infected chicken with *T. gondii*.

Results in the present study were closed to result of (١٢) that found vacuolar degeneration in liver. Sinusoidal places were dilated at few places. Cell swelling and individual cell necrosis of hepatocytes was also present. Plasma cells were observed at the site of inflammation. Bile duct hyperplasia was also recorded in the portal area. According to (٢٧), the changes of individual cell might be due to the release of toxin(s) by the parasites, lymphokines by the inflammatory cells or small infarcts due to localized blood vessel occlusions at sites of parasite invasion.

Based on muscular tissue sections (Figure 4), the sarcoplasm of skeletal muscle fibers showed normal in cross and longitudinal sections and the perimysium was lodged with cellular aggregation of fibroblast, WBCs and possible parasite (A,B). The skeletal muscle fibers of other section demonstrated the presence of parasitic bodies, which are resting in the epimysium also (C). Control specimen of muscular tissue was normal (D).

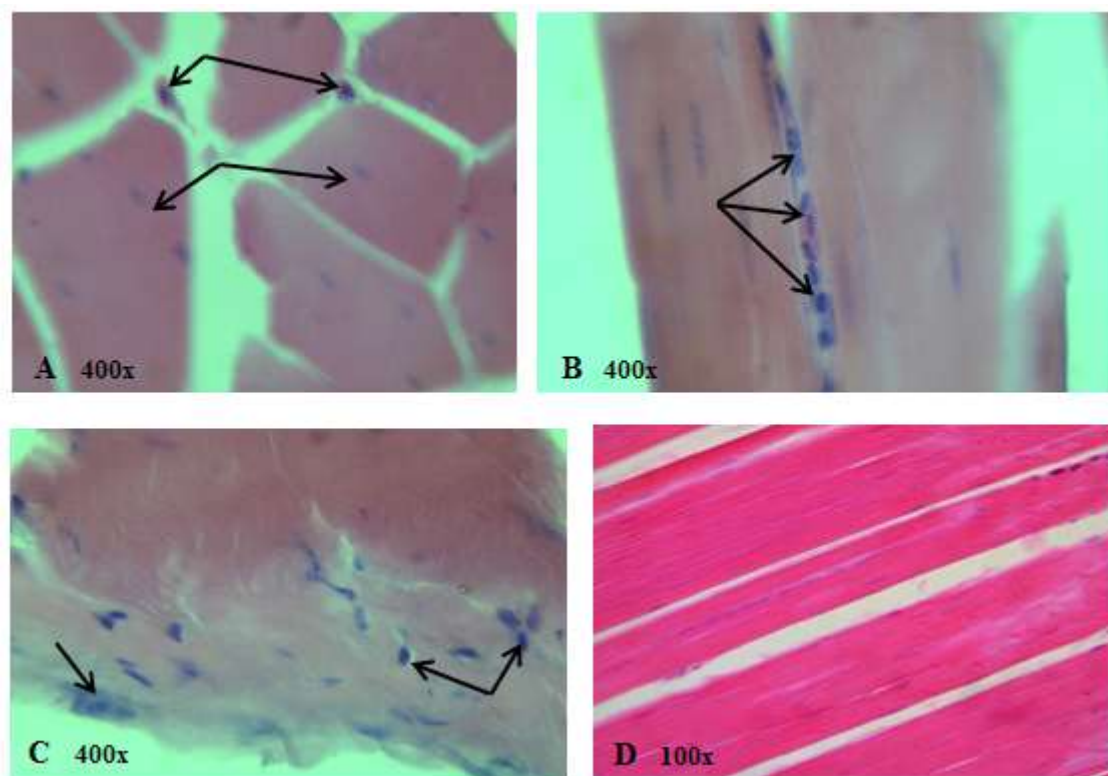

Figure 4: Muscular tissue sections of infected chicken with *T. gondii*.

Based on (٧٤) that mentioned muscular toxoplasmosis with clear lesions and mononuclear cells infiltration can be happen, there are ample data from chickens indicating that *T. gondii* encysts in muscle more efficiently than in the brain.

References

1. Sonar, S.S. and Brahmabhatt, M.N. (2010). Toxoplasmosis: an important protozoan zoonosis. Vet. Wrld. 3 (9): 436-439.
2. World Organization for Animal Health (OIE) (2008). Manual of diagnosis tests and vaccines for terrestrial animals (mammals, birds and bees). 6th ed., vol. 2, 1343 pp.
3. Gennari, S.M., Camargo, L.M.A., Labruna, M.B., Marcet, P.L., Vianna, C.B. and Lehmann, T. (2006). *T. gondii* isolates in free-range chickens from Amazon/ Brazil. J. Parasitol. 92: 36-40.
4. Meral, T., Aysun, K., Yusuf, P., and Yasemin, I.B. (2011). Evaluation of *T. gondii*, cytomegalovirus & rubella seroprevalences between pregnant women in Denizli. Turk. J. Med. Sci. 41 (1): 159-164.
5. Bancroft, J.D. and Stevens, M. (1982). Theory and practice of histological teaching. 2nd ed., Charchill, Livingstone, N.Y. 662 pp.
6. Al-Jebouri, M., Al-Janabi, M. and Ismail, H. (2013). The prevalence of toxoplasmosis among female patients in Al-Hawija and Al-Baiji Districts in Iraq. Open J. Epidemiol. 3: 85-88.
7. AL-kalaby, R.F., AL-Fatlawi, S.N. and Sultan, B.A. (2016). Relationship between abortion & *Toxoplasma gondii* in aborted women in Najaf province. Sci. J. Kerbala Univ. 14(1): 177-185.
8. Jasim, M., Ali, A.I. and Majeed, H.A. (2011). Serological diagnosis of TORCH in both aborted and non aborted women in Waste. Tik. Med. J. 17(2): 141-147.
9. Polat, Y., Karabulut, A., Isik, B., Turk, M. and Karabulut, A. (2011). Evolution of *T. gondii*, *Rubella* and *CMV* seroprevalences

- among pregnant women Denizili. Turk. J. Med Sci. 41: 159-164.
10. Aynioglu, A., Altunok, E.S. and Aynioglu, O. (2015). Seroprevalence of *T. gondii*, CMV and Rubella among pregnant women in north/western Turkey. Acta. Clin. Belg. J. 70: 321-324.
 11. Mohammed, K.G. (2011). Serological and molecular assays used to identify Toxoplasmosis among aborted Women. Ph.D. thesis. Coll. Med., Univ. of Kufa.
 12. A'aiz, N.N. (2010). Genotyping analysis to determine the lineages types of *T. gondii* with study of autoantibodies production. Ph.D. Thesis. Coll. Sci. Kufa Univ.
 13. Akhtar, M., Ahmed, A.A., Awais, M.M., Saleemi, M.K., Ashraf, K. and Hisczynska-Sawicka, E. (2014). Seroprevalence of *Toxoplasma gondii* in the backyard chickens of the rural areas of Faisalabad, Punjab, Pakistan. Int. J. Agric. Biol. 16: 1105-1111.
 14. Miller, H.R.P., (1990). Immunity to internal parasites. Rev. Sci. Tech. Off. Int. Epiz. 2: 301-313.
 15. Roberts, C.W., Walker, W. and Alexander, J. (2001). Sex-associated hormones and immunity to protozoan parasites. Clin. Microbiol. Rev. 14: 476-488.
 16. de Silva, D.S., Bahia, O.L.M.G., Shen, S.K., Kwok, O.C.H., Lehman, T. and Dubey, J.P. (2003). Prevalence of *Toxoplasma gondii* in chickens from an area in Southern Brazil highly endemic to humans. J. Parasitol. 89: 394-396.
 17. Tasawar, Z., Aziz, F., Lashari, M.H., Shafi, S., Ahmad, M., Lal, V. and Hayat, C.S. (2012). Seroprevalence of human toxoplasmosis in southern Punjab, Pakistan. Pak. J. Life Soc. Sci. 10: 48-52.
 18. Zhao, G.W., Shen, B., Xie, Q., Xu, L.X., Yan, R.F., Song, X.K., Hassan, I.A. and Li, X.R. (2012). Detection of *Toxoplasma gondii* in free-range chickens in China based on circulating antigens and antibodies. Vet. Parasitol. 185: 72-77.
 19. AL-Jubouri, S.A. (2010). Internal and external parasitic infections in domestic chickens in city of Diwaniyah. Master thesis. Coll. Edu., Univ. Qadisiyah.
 20. Buti, A.T. (2012). A diagnostic study of congenital cones in the turkey in some areas of Mosul province. Iraqi J. Vet. Sci. 23: 57-62.
 21. Zakaria, E.G. (2011). Detection of Anti- *T. gondii* in different meat juices. Raf. J. Sci. 22(4): 17-25.
 22. Dubey, J.P., Graham, D.H., Blackston, C.R., Lehmann, T., Gennari, S.M., Ragozo, A.M.A., Nishi, S.M., Shen, S.K., Kwok, O.C., Hill, E. and Thulliez, P. (2002). Biological and genetic characterization of *T. gondii* isolates from chickens from Sao Paulo Barazil. Int. J. Parasitol. 32: 99-105.
 23. Dubey, J.P. (2002). A review of toxoplasmosis in wild birds. Vet. Parasitol. 106: 121-153.
 24. Dubey, J.P. (2010). *Toxoplasma gondii* infections in chickens (*Gallus domesticus*): prevalence, clinical disease, diagnosis and public health significance. Zoon. Pub. Hlth. 57: 60-73.
 25. Salibay, C.C. and Claveria, F.G. (2005). Serologically confirmed *Toxoplasma gondii* infection in Philippine *Rattus* spp. and its histopathology in *Mus musculus*. Philippine J. Sci. 134 (2): 95-104.
 26. Parlog, A., Schlüter, D. and Dunay, I.R. (2015). *Toxoplasma gondii*-induced neuronal alterations. Parasit. Immunol. 37: 159-170.
 27. Ferguson, D.J., Graham, D.I. and Hutchinson, W.M. (1991). Pathological changes in the brains of mice infected with *Toxoplasma gondii*: a histological, imunocytochemical and ultrastructural study. Int. J. Exp. Pathol. 72: 463-474.

الانتشار المصلي للمقوسة الكونديه في البشر والدجاج مع تأثيرات النسيجية على أعضاء الدجاج الداخلية في منطقة الدور ، محافظة صلاح الدين

سيناء ناجي محسن الدوري^١، الشيماء محمد جاسم^٢، علي محمد عبد^٢ وساريا ناجي محسن^٢

^١ كلية طب الأسنان/ جامعة تكريت.

^٢ قسم علوم الحياة/ كلية العلوم/ جامعة تكريت.

الخلاصة

هدفت الدراسة الحالية الى الكشف عن طفيلي المقوسة الكونديه في البشر والدجاج في منطقة الدور، محافظة صلاح الدين، والتأثيرات النسيجية للمقوسة الكونديه في بعض الأعضاء الداخلية (الدماغ والكليتين والكبد والعضلات) في الدجاج. تم تسجيل نتائج إيجابية لمعدل الانتشار المصلي لداء المقوسات الكونديه في البشر بنسبة ٢٢.٣% مع أعلى معدل لانتشار IgG والذي سجل ١٤.١%. بالاعتماد على الجنس، تم تسجيل ارتفاع معنوي لداء المقوسات في الذكور ٢٧.٣% مقارنة بالإناث ١٢.٧%، بينما تبعاً للعمر فقد تم تسجيل فروقات معنوية بين الفئات العمرية، حيث أن أعلى نسبة انتشار مصلي كانت ٢٧.٨% في الفئة العمرية ٣١-٤٠ سنة. أما الانتشار المصلي لداء المقوسات الكونديه في الدجاج فقد كان بنسبة مئوية ٦٦.٧%. كما تم تسجيل تأثيرات نسيجية مختلفة في الدراسة الحالية مثل انسداد الأوعية الدماغية في نسيج القشرة الدماغية مع تشكّل فجوات في المناطق الخارجية من الدماغ، ضمور كيببات الكلى في القشرة الكلوية، وجود كتل من خلايا الكبد مع وجود خلايا Kupffer وكذلك تجمع خلوي للأرومات الليفية وكريات الدم البيضاء في العضلات.